Entomology for the clinician







Introduction and talk outline

What is entomology?

Recognition of disease vectors

- mosquitoes
- ticks and mites
- lice and bugs
- biting flies & myiasis

Envenomisation due to arthopods

Delusory parasitosis

What is entomology?

"The scientific study of insects"

Generally encompasses other arthropods:

- arachnids
- (snails)

Clinical relevance?

- disease vectors
- biting + stinging nuisance
- allergic reactions
- envenomation
- psychological issues

Mosquitoes

Major disease vector

- malaria
- dengue
- yellow fever
- filariasis
- Japanese encephalitis...

Large variability in species with different behaviour and ecology

- implications for disease control

We will look at Anopheles, Aedes & Culex

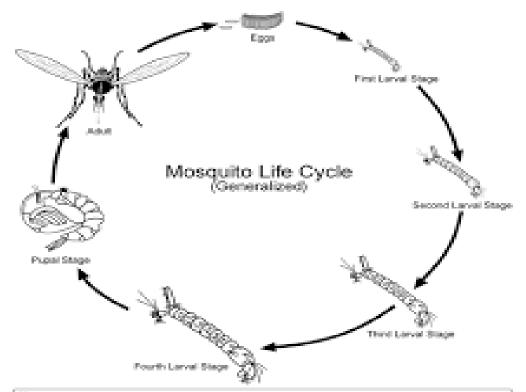

Nate: Each larvel stage is larger than the previous one. Bilotting occurs between each larvel and pupel stage. Larvel and supol stages are equate.

Anopheles sp.

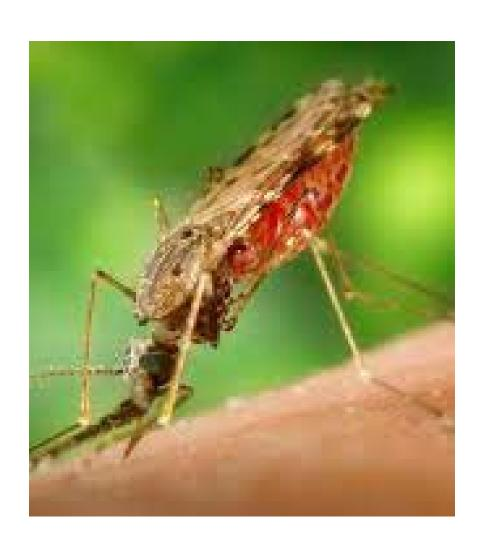

Major malaria vector (*An. gambiae*)
"Abdomen in the air"
Typically bite at night *An. gambiae* breeding sites difficult to target
Bed nets have had a major impact
Can also transmit filariasis

Culex sp.

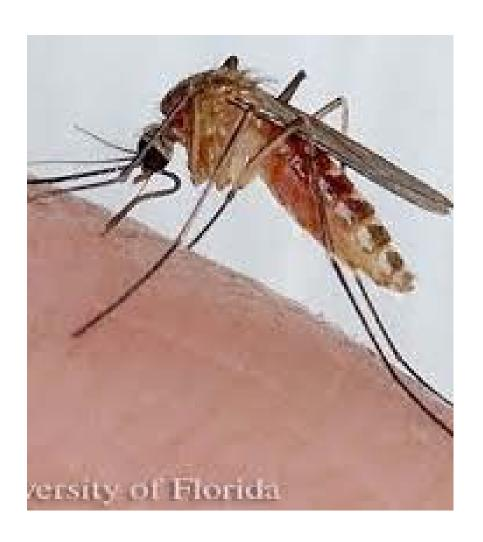

Vector of JEV, WNV + filariasis
Biting nuisance
"Head out of line of body"
Plain brown body and unspotted legs
Commonly breed in stagnant dirty
water (pit latrines etc)
Targeting breeding site can be successful

Culex control



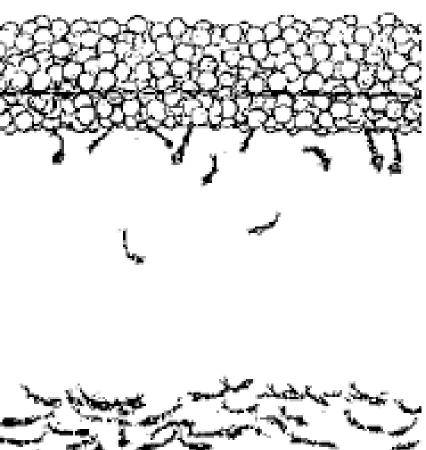

Aedes sp.



Vector for dengue, chikungunya and yellow fever
"Head out of line of body" (culicine)
Black and white patterns
Ae. aegypti vs. Ae. albopictus
Standing water in homes – breeding sites
Vector control – personal repellents
?Potential role of Wolbachia

Ticks





Small arachnids

Ixodidae (hard ticks) & Argasidae (soft ticks) Wide range of diseases – Lyme, RMSF, babesiosis, Crimean Congo haemorrhagic fever...

Need to remove attached tick carefully
Tick control difficult - ?guineafowl...
Insect repellents (DEET) and appropriate
clothing can help protect
Potential role for prophylactic doxycycline



Mites

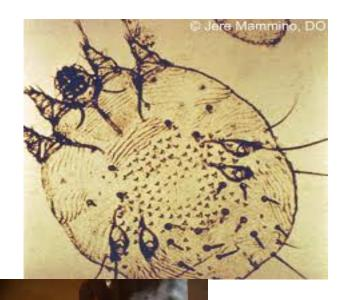

Small arachnids

Range of diseases: scabies, scrub typhus "Chiggers"

House dust mite implicated in allergy Demodex mites may have a role in rosacea Wearing long clothing and DEET-containing repellents can prevent bites

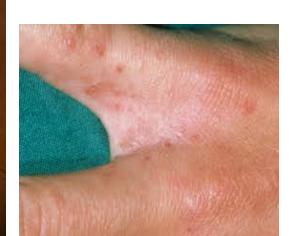

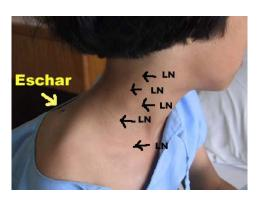

Lice





Small wingless insects
Cause Pediculosis
Head lice and pubic lice not implicated in disease transmission (cause itching)
Body louse: epidemic typhus, trench fever, louse-borne relapsing fever
Delousing – malathion, permethrin

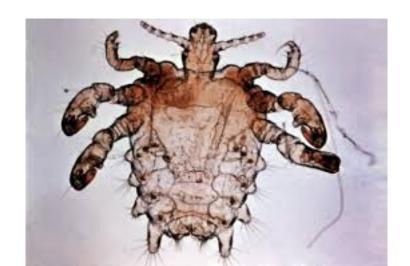

Bugs



Hemiptera or "true bugs"

Bed bugs: biting nuisance and spreading problem

- theoretical risk of hepatitis B transmission

Reduviid bugs (assassin bugs or kissing bugs) vector
of Chagas disease (*Trypanosoma cruzii*)





Other biting flies

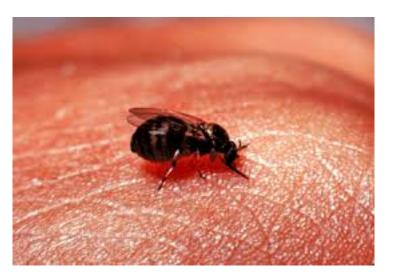

Simulium (black fly) – vector of onchocerciasis Tsetse fly – vector of human African trypanosomiasis Sandfly – vector of leishmaniasis





Bite prevention

DEET-based (N,N-diethyl-3-methylbenzamide) repellents best

- 10-35% probably OK for most instances
- 20% picaridin is an alternative (but less effective)
- use of permethrin-treated clothing
- regular inspection of skin for ticks important
- Botanical devices and electronic devices not effective

Bed nets

Antihistamines and topical corticosteroids for bite reactions

Wolbachia – common intracellular bacteria infecting invertebrates

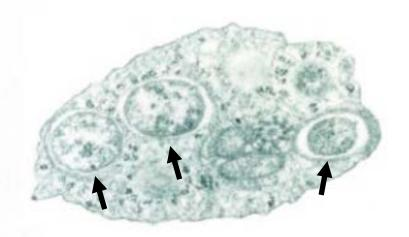

Wolbachia bacteria within an insect cell





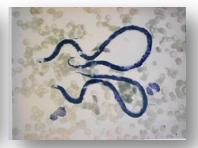



Specific to invertebrate host Normally symbiotic Spread from mother to offspring



A Wolbachia Symbiont in Aedes aegypti Limits Infection with Dengue, Chikungunya, and Plasmodium

Luciano A. Moreira^{1, 2}, Iñaki Iturbe-Ormaetxe¹, Jason A. Jeffery³, Guangjin Lu³, Alyssa T. Pyke⁴, Lauren M. Hedges¹, Bruno C. Rocha², Sonja Hall-Mendelin⁵, Andrew Day⁵, Markus Riegler^{1, 6}, Leon E. Hugo³, Karyn N. Johnson¹, Brian H. Kay³, Elizabeth A. McGraw¹, Andrew F. van den Hurk^{4, 5}, Peter A. Ryan³ and Scott L. O'Neill¹, Andrew F. van den Hurk^{4, 5}, Peter A. Ryan³ and Scott L.



- School of Biological Sciences, The University of Queensland, Brisbane QLD 4072, Australia
- ² René Rachou Research Institute- FIOCRUZ, Belo Horizonte MG, Brazil
- Queensland Institute of Medical Research, Post Office Royal Brisbane Hospital, Brisbane QLD 4029, Australia
- ⁴ Virology, Queensland Health Forensic and Scientific Services, Coopers Plains QLD 4108, Australia
- ⁵ School of Chemical and Molecular Biosciences, The University of Queensland, Brisbane QLD 4072, Australia Received 17 September 2009; revised 2 November 2009; accepted 12 November 2009. Published: December 24, 2009. Available online 24 December 2009.

Summary

Wolbachia are maternally inherited intracellular bacterial symbionts that are estimated to infect more than 60% of all insect species. While Wolbachia is commonly found in many mosquitoes it is absent from the species that are considered to be of major importance for the transmission of human pathogens. The successful introduction of a life-shortening strain of Wolbachia into the dengue vector Aedes aegypti that halves adult lifespan has recently been reported. Here we show that this same Wolbachia infection also directly inhibits the ability of a range of pathogens to infect this mosquito species. The effect is Wolbachia strain specific and relates to Wolbachia priming of the mosquito innate immune system and potentially competition for limiting cellular resources required for pathogen replication. We suggest that this Wolbachia-mediated pathogen interference may work synergistically with the life-shortening strategy proposed previously to provide a powerful approach for the control of insect transmitted diseases.

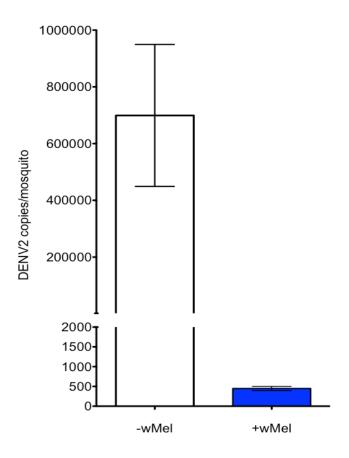

Total DENV levels for wMelinfected females is ~1500 fold fewer than wildtypes

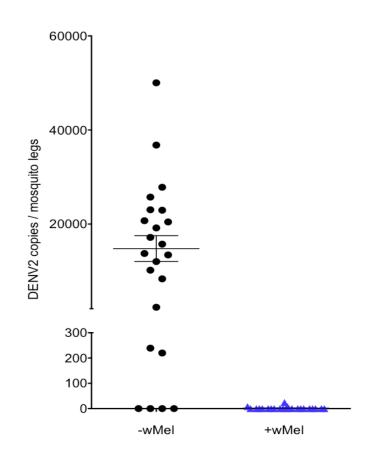

Overall disseminated virus levels in the legs of wMel-infected females were ~2600 fold lower than in wildtype mosquitoes:

A 40 year old man presents to your hospital

- Usually fit and well
- 1 week of an itchy swelling on his forearm
- Saw GP: prescribed flucloxacillin not better
- Day before presenting extracted a "maggot" from his arm...
- No travel outside London for 1 year
- What else do you want to know?
- What would you do?



Author's personal copy

Transactions of the Royal Society of Tropical Medicine and Hygiene 104 (2010) 374-375



Contents lists available at ScienceDirect

Transactions of the Royal Society of Tropical Medicine and Hygiene

journal homepage: http://www.elsevier.com/locate/trstmh



Case Report

The dangers of an adventurous partner: Cordylobia anthropophaga infestation in London

J.S. Whitehorn a,b,*, C. Whitehorn b, N.A. Thakrar c, M.J.R. Hall d, P. Godfrey-Faussett a,b, R. Bailey a,b

- a Hospital for Tropical Diseases, University College London Hospitals NHS Trust, UK
- b London School of Hygiene & Tropical Medicine, UK
- 6 Holly Road Medical Centre, London, UK
- ^d Natural History Museum, London, UK

ARTICLE INFO

Article history:

Received 7 August 2009 Received in revised form 11 September 2009 Accepted 11 September 2009 Available online 8 October 2009

Keywords: Cutaneous myiasis Cordylobia anthropophaga returning travellers

ABSTRACT

We describe a case of cutaneous myiasis caused by Cordylobia anthropophaga acquired in the UK from contact with another person's clothes. We propose that this diagnosis should be considered in both returning travellers and also their household contact.

© 2009 Royal Society of Tropical Medicine and Hygiene. Published by Elsevier Ltd. All rights reserved.

1. Introduction

Cutaneous myiasis is occasionally seen in travellers from endemic areas. We report a case of cutaneous myiasis acquired in the UK after contact with clothes of a returning traveller. We propose that this diagnosis should be considered both in travellers with skin lesions and also their household contacts.

2. Case report

A previously healthy 40-year-old man presented to our tropical medicine clinic on 29 April 2009 after extracting a maggot from his forearm. In the week prior to

E-mail address: james.whitehorn@uclh.nhs.uk (I.S. Whitehorn).

presentation he had developed an itchy swelling with associated erythema on his right forearm. He attended his local emergency department where it was thought that he had scratches from gardening that had become infected. He was prescribed flucloxacillin which did not help his symptoms. The following day he saw his general practitioner (GP) and was given a tetanus booster and advised to place the forearm in hot water to help the swelling. After taking his GP's advice he was alarmed to see a maggot protruding from his forearm. Remaining calm he used a pair of tweezers to extract the intact maggot, which he took to his doctor. His GP had seen similar cases when he lived in Africa and referred him to the Hospital for Tropical Diseases. The maggot was identified as a third instar larva of C. anthropophaga (Figure 1). On review of our patient's travel history he had been no further afield than Italy. However his partner had recently returned from a trip to rural Uganda. She had washed her clothes but had not ironed them.

^{*} Corresponding author. Present address: Hospital for Tropical Diseases, Mortimer Market Centre, Capper Street, London WC1E 6JB, UK. Tel: +448 485 155 5000.

Myiasis

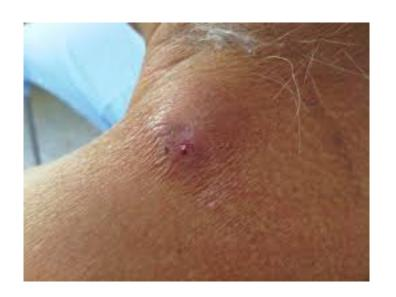

Parasitic infection of the body by fly larvae
Cutaneous myiasis quite common
Other forms rarer – associated with necrotic wounds
Tumbu fly myiasis prevented by ironing
clothes

Tumbu larvae can be removed by applying petroleum jelly and use of tweezers; bot fly larvae more difficult to extract...

Myiasis = major problem in agriculture (screw worm)





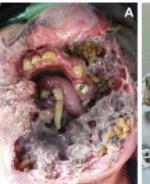

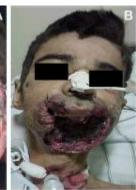

Delusional parasitosis

Delusional belief that the sufferer is infested with parasites

Form of psychosis – also called Ekbom's syndrome

Prominent symptom is "formication" – sensation that something is crawling on the skin

"Matchbox sign"

Can be treated with antipsychotic drugs but patients may resist the diagnosis

Insect/arachnid envenomation











Scorpion envenomation

Mild envenomation: analgesia, cleansing of sting site, tetanus booster + observation

Severe envenomation: restlessness, muscle fasciculation, cranial nerve dysfunction and hypersalivation

Severe disease – intensive care management; antivenom for severe envenomation

Management of spider bites

Medically important spiders: widow spiders, recluse spiders, Australian funnel web spiders

Most bites just require analgesia and supportive care – recluse spider bites can become necrotic

Widow spider bites cause severe muscle pain – severe abdominal pain with rigidity can mimic acute surgical abdomen (latrodectism)

Widow antivenom can reduce pain and need for hospitalisation